# CASE PRESENTATION

S. Suchitra

3rd Year MBBS

MVJ Medical College and Research Hospital

# Demographic Data

- Name:  Mrs. XYZ
- Age: 65 years
- Gender: Female
- Occupation: Farmer
- Address: Gautam Colony,  KEB Circle Hoskote.
- Income : Rs. 4000 /month
- Socio economic status:  Upper Middle Class
  (Mod. BG Prasad Classification)
- Date of Admission: 28th January 2020.
- Date of Examination : 29th January 2020.

# Chief Complains

- Diminution of vision in right eye since 2 years.

# History of Presenting Illness.

Patient was apparently normal 2 years back after which she noticed diminution of vision in the right eye which was insidious in onset, gradually progressive and painless.

Both for far and near vision.

Vision improves in bright light compared to dim light.

- No history of glare
- No history of uniocular diplopia
- No history of colored halos
- No history of blackspots
- No history of redness and pain
- No history of watering or discharge
- No history of browache or headache

# Past History

- Patient is known case of Diabetes Mellitus since 5 years and is under regular medication.
- No history of hypertension, asthma or any chronic illnesses.
- Patient had similar complains in the left eye 1 year back for which she consulted an ophthalmologist and has undergone surgery in the left eye.

  Patient used eye drops after surgery for 1 month which has been tapered and stopped.  No history of use of spectacles.

# Family History

- No significant family history

# Personal History

- Diet: Mixed
- Appetite: Normal
- Sleep: Adequate
- Bowel  & Bladder habits: Regular
- No ill habits.

# Summary

This is a case of a 65 years old female farmer a known case of diabetes presenting with complain of diminution of vision in right eye since 2 years and has undergone surgery in the left eye 1 year back.

# General physical examination

Patient aged about 65 years conscious, cooperative, well oriented to time, place and person.

Moderately built and well nourished.

Height = 160cm Weight = 70kg

BMI = 27.3 kg/m2

- No pallor.
- No icterus.
- No cyanosis.
- No clubbing.
- No generalized lymphadenopathy.
- No edema.

Vitals:

1. Pulse rate: 76beats/min
2. Blood pressure: 130/80 mm of Hg of left arm in sitting position
3. Respiratory rate: 17cycles/min, thoracoabdominal type
4. Temperature: Afebrile

# Systemic Examination

- **Cardiovascular system:**

  Sounds S1 and S2 heard. No murmurs

- **Respiratory system**

  Normal  vesicular breath sounds heard.

- **Abdominal examination**.

  No mass per abdomen

  No organomegaly

- **CNS examination.**

  No neurological deficit present.

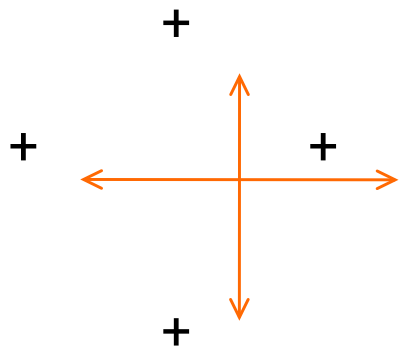
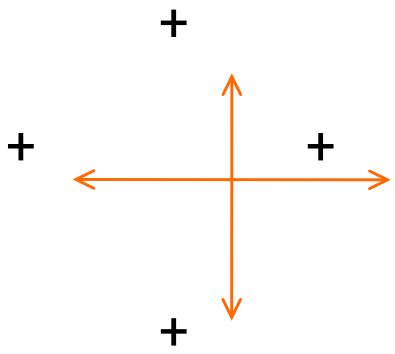
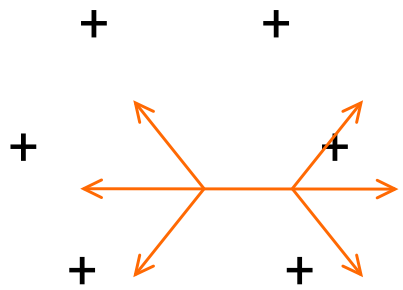
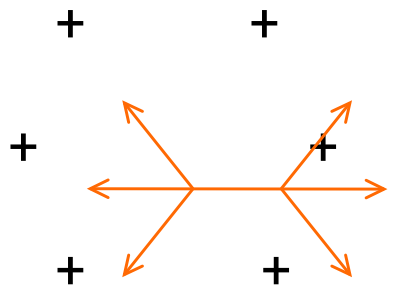
# OCULAR EXAMINATION

- Head Posture : Normal
- Facial Symmetry : Symmetrical
- Ocular Symmetry : Symmetrical

| | RIGHT SIDE | LEFT SIDE |
|---|---|---|
| **Visual Acuity** | | |
| ***Distant Vision*** | Counting fingers at 3m | Counting fingers at 6m |
| ***Near Vision*** | Not checked | Not checked |
| ***Pin Hole*** | Not done | Not done |

| | RIGHT SIDE | LEFT SIDE |
|---|---|---|
| **Eyebrows** | Normal | Normal |
| **Eye Lids** | Normal | Normal |
| **Eye Lashes** | Normal | Normal |
| **Conjunctiva** | Normal | Normal |
| **Cornea** | Arcus Senilis is seen<br>Normal in size, shape, surface, sensations and transparency | Arcus Senilis is seen<br>Normal in size, shape, surface, sensations and transparency |
| **Sclera** | Normal | Normal |
| **Anterior Chamber** | Normal in depth and optically clear | Normal in depth and optically clear |

| | RIGHT SIDE | LEFT SIDE |
|---|---|---|
| **Iris** | Normal in color and pattern | Normal in color and pattern |
| **Pupil** | Round Regular and reacts to light | Round Regular and reacts to light |
| **Pupillary Reaction**<br>***Direct***<br>***Consensual*** | Reacts Briskly<br>Reacts Briskly | Reacts Briskly<br>Reacts Briskly |
| **Lens** | Greyish white opacity is seen<br>Iris Shadow seen | Shimmering Light Reflex seen |
| **Lacrimal Apparatus** | Roplas negative | Roplas negative |
| **Orbital Margins** | Normal | Normal |

| | RIGHT SIDE | LEFT SIDE |
|---|---|---|
| **Ocular Movements**<br>**Ductions** |  |  |
| **Versions** | Free and Full in all direction<br>  | Free and Full in all direction<br>  |

# Provisional Diagnosis

- It is a case of

  Right eye Senile Immature Cataract

  Left eye Pseudophakia.

# Thank You

